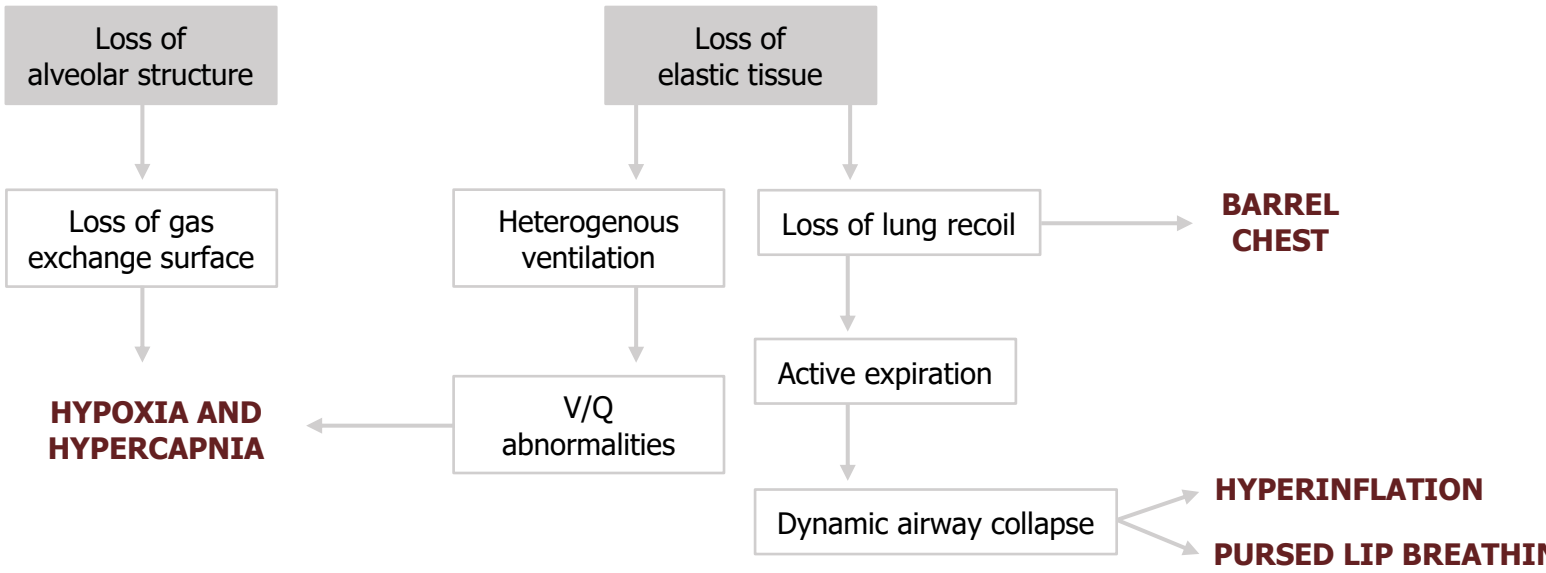
Loss of alveolar structure
Loss of elastic tissue
Loss of gas exchange surface
Heterogenous ventilation
Loss of lung recoil
BARREL CHEST
HYPOXIA AND HYPERCAPNIA
V/Q abnormalities
Active expiration
Dynamic airway collapse
HYPERINFLATION
PURSED LIP BREATHIN